# CASE REPORT Open Access



# A rare case of spontaneous bladder wall abscess mimicking bladder tumour in young women

Zico Yusuf Alfarizi<sup>1</sup>, Eko Subekti<sup>2</sup>, Danarto<sup>1</sup> and Prahara Yuri<sup>1\*</sup>

### **Abstract**

**Introduction** Abscess of the bladder wall is a rare urological disorder, with a few cases recorded in the literature. The finding of a bladder wall mass via computed tomography (CT) imaging in a visiting patient is the subject of this report.

**Case discussion** A 37-year-old woman with persistent pain in the suprapubic area and lower urinary tract symptoms was examined as a case study. Through a CT scan revealed an inhomogeneous structure in the anteroinferior part of the right bladder. A cystoscopy procedure followed by transurethral resection was performed to remove the mass, which was found to be an abscess. A Foley catheter with irrigation was administered after surgery, and the patient goes home in three days.

**Conclusion** the patient had no symptoms or discomfort in the lower urinary tract after follow-up. Despite the rarity of bladder wall abscesses, cystoscopy can be used to aid diagnosis. Transurethral resection of bladder wall can reduce the mass and eliminate the possibility of malignancy.

Keywords Case report, Bladder wall abscess, Bladder abscess, Benign bladder tumour

## Introduction

Abscess in the bladder wall is an extremely uncommon condition. Three reports have been found in the current literature regarding bladder wall abscess [1-3].

The etiology, epidemiology, clinical manifestations, and management of bladder wall abscesses remain unclear currently owing to the lack of literature on the subject. A comprehensive examination of the relevant literature indicates that the occurrence rate of abscesses in the urachus and intramural space is marginally greater than that of abcesses that affect the bladder wall. Therefore, we present a case report detailing an illness in female patients that was documented at the Regional General Banyumas Hospital, located in Central Java, Indonesia. This case report serves as the preliminary record of a bladder wall abscess that was identified prior to, during, and after transurethral resection of bladder mass. This case report of urological surgery aimed to elucidate an uncommon clinical phenomenon [4–6]. This case report is in line with the SCARE Criteria [7].

\*Correspondence: Prahara Yuri prahara.yuri@ugm.ac.id

<sup>1</sup>Urology Division, Department of Surgery, Faculty of Medicine, Public Health, and Nursing, Universitas Gadjah Mada / Dr. Sardjito Hospital, Jl. Kesehatan No.1, Yogyakarta 55281, Indonesia

<sup>2</sup>Urology Division, Department of Surgery, Regional General Banyumas Hospital, Jl. Rumah Sakit No.1, Karangpucung, Kejawar, Kec. Banyumas, Kabupaten Banyumas, Jawa Tengah 53192, Indonesia



© The Author(s) 2024. **Open Access** This article is licensed under a Creative Commons Attribution 4.0 International License, which permits use, sharing, adaptation, distribution and reproduction in any medium or format, as long as you give appropriate credit to the original author(s) and the source, provide a link to the Creative Commons licence, and indicate if changes were made. The images or other third party material in this article are included in the article's Creative Commons licence, unless indicated otherwise in a credit line to the material. If material is not included in the article's Creative Commons licence and your intended use is not permitted by statutory regulation or exceeds the permitted use, you will need to obtain permission directly from the copyright holder. To view a copy of this licence, visit http://creativecommons.org/licenses/by/4.0/.The Creative Commons Public Domain Dedication waiver (http://creativecommons.org/publicdomain/zero/1.0/) applies to the data made available in this article, unless otherwise stated in a credit line to the data.

Alfarizi et al. BMC Urology (2024) 24:109 Page 2 of 4

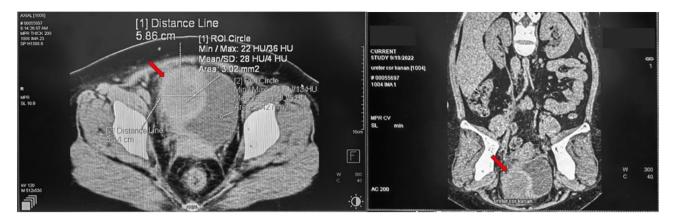

Fig. 1 CT scan of the abdomen with contras demonstrating a bladder wall abscess ((a) red arrow) and a 5.86 × 5.14 cm delta 28 HU density in the right anteroinferior bladder wall

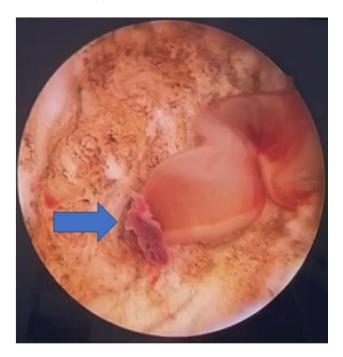

**Fig. 2** A resection was carried out on the bladder wall, and white-yellow purulent discharge came out. (Blue arrow)

# **Case presentation**

A female patient with normal BMI, 37 years of age, complained of chronic suprapubic pain and lower urinary tract symptoms (LUTS) for seven days. She had no entorological problems or gynecological problems or previous pelvic and urological surgeries. She was febrile on admission, with temperatures more than 38.5 °C. Blood and urine laboratory results were within normal limits. Computed tomography (CT) of the abdomen and pelvis revealed an inhomogeneous lesion in the right anterolateral bladder wall and other findings in both enterological and gynecological organs within normal limits. This lesion suggested a bladder tumour with differential diagnosis a bladder wall abscess caused by Hounsfield unit

(HU) findings. Furthermore, computed tomography (CT) analysis revealed a tissue density of delta HU 28, measuring approximately  $5.8 \times 5.14$  cm. (Fig. 1).

The patient underwent cystoscopy, wall biopsy, and transurethral resection of a bladder tumour. Cephalosporin group II was administered as preoperative antibiotics and paracetamol was administered intravenously for pain and febrile release. The patient had no others comorbidities such as diabetes and hypertension, and no other medications, such as immunosuppression. She was a passive smoker. Her physical examination result were within normal limits. During Cystoscopy, we found an unidentified elevated lesion on the bladder wall, similar to a tumour, particularly at the base, right anterolateral to the urethra (Fig. 2). Transurethral resection of the mass was performed to obtain a specimen for pathological analysis.

Purulent discharge (white-yellow colour) was accompanied by blood removal during transurethral resection of the entire bladder mass. All remaining exudate was removed until the bladder wall cavity was completely clean down to the base of the abscess (Fig. 3). Approximately 50 mL of purulent fluid was completely extracted and sent for culture. The tissue and base of the bladder abscess were subjected to a pathological analysis. After deroofing and evacuation of the abscess, we evaluated the bladder wall and obtanied good results without any complications such as bladder perforation. A 3-way Foley catheter with a 24-French orientation was inserted using saline irrigation. Irrigation and catheter removal were performed on the first day and third day, respectively. The patient was discharged from the hospital and administered the antibiotic cefixime for one week after the procedure. No complications were found during hospitalization.

Cultures on the lesion and urine did not grew up. On histological examination, inflammation of the urothelium and the tissue surrounding the abscess base did not indicate malignancy. The presence of small focal colonies Alfarizi et al. BMC Urology (2024) 24:109 Page 3 of 4

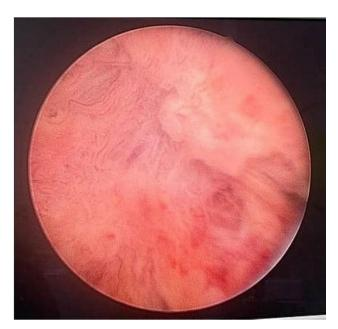

Fig. 3 Base of bladder wall abscess

with cellular characteristics on the surface of the urothelium was indicated by chronic cystitis with moderate proliferative activity and no papillary, in situ, or invasive malignancy. Two weeks after the procedure, the patient was followed up. She denied any symptoms of lower urinary tract or suprapubic abdominal discomfort. The patient was active and worked well.

### **Discussion and conclusion**

Bladder wall abscess is rare. Only three cases on adult patient that were documented [1–3]. A young man presented with significant dysuria and severe discomfort in the perineum [1], an elderly woman presented with a psoas abscess [2], and a 20-year-old male presented with a 2-week history of suprapubic pain, lethargy and intermittent fever [3]. In paediatric cases, spontaneous bladder wall abscesses are present in the neurogenic bladder [8, 9]. Bladder wall abscesses, among those that have been documented, exhibit a diverse array of clinical characteristics and presentations within healthcare facilities.

Our patient complained of suprapubic pain and LUTS, and had no prior urological, enterological and ginecological diseases. The observed variations could potentially be attributed to anatomical varitions between the urinary tracts of males and females, in addition to the patient's age. The bladder lesion remained unidentified due to her lack of documented attendance at routine health-care facilities. Recurrent urinary tract infections (UTIs) can induce abscess development. It is well established that recurrent infections induce changes in the epithelial cell wall during infancy. Furthermore, the immunosuppressive effects of medications that are not prescribed by a physician are a contributing factor. The patients

consumed a glass of herb daily, consisting of steroids (dexamethasone) [10, 11]. Additionally, recurrent urinary tract infections have been documented in the patients' medical histories. This indicates that individuals are afflicted with abscess development in the urinary tract.

The cause of bladder abscess is unknown [1]. Sepsis condition might be one of the possibility factors, although it could be spontaneous. Hematogenous spread might be contributed to the development of a bladder wall abscess during sepsis confitions [3]. In women with bladder wall abscesses, endoscopy intervention with cystoscopy might be a safe procedure with minimal complication and got the patient satisfaction [12].

In conclusion, the pathophysiological mechanisms underlying the development of bladder wall abscess remain unclear. Bladder wall abscesses treated with incision, drainage, and antibiotic treatment yielded satisfactory results.

# Acknowledgements

None.

### Author contributions

ES, ZYA designed, directed and performed the operation. D, PY analysed and interpreted the patient data. All authors read and approved the final manuscript.

### **Funding**

None.

### Data availability

The datasets used and/or analysed during the current study are available from the corresponding author on reasonable request.

### **Declarations**

### Ethics approval and consent to participate

Not Applicable.

# Consent for publication

Written informed consent was obtained from the patient for publication and any accompanying images. A copy of the written consent is available for review by the Editor-in-Chief of this journal on request.

### **Competing interests**

The authors declare no competing interests.

Received: 28 February 2024 / Accepted: 10 May 2024 Published online: 18 May 2024

### References

- Mitchell S. Abscess in the neck of the bladderitle. Bost Med Surg J. 1850;43(19):374.
- Abdullatif VA, Novack J, Shalhoub PJ, Campbell TG, Abbott JE. A rare case of a bladder neck abscess masquerading as a benign mass. Case Rep Urol. 2022;2022(Fig 1):1–4. https://doi.org/10.1155/2022/9966553
- Lawrentschuk N, Gani J, Bolton DM, Angus D. Spontaneous bladder wall abscess. J Urol. 2004;171(6 l):2379. https://doi.org/10.1097/01. ju.0000123987.73307.f6
- Loertzer H, Höhne SO, Finke R, Fornara P. Intramural bladder-wall abscess: a late complication arising after a urethrocystoscopy? Pediatr Surg Int. 2005;21(4):323–5. https://doi.org/10.1007/s00383-004-1348-7

Alfarizi et al. BMC Urology (2024) 24:109 Page 4 of 4

- Walker C. A case report of urachal abscess: a rare differential in adult abdominal pain. Hawaii Med J. 2010;69(2):35–6.
- Elkbuli A, Kinslow K, Ehrhardt JD, Hai S, McKenney M, Boneva D. Surgical management for an infected urachal cyst in an adult: case report and literature review. Int J Surg Case Rep. 2019;57:130–3. https://doi.org/10.1016/j. ijscr.2019.03.041
- Agha RA, Franchi T, Sohrabi C, et al. The SCARE 2020 guideline: updating consensus surgical case report (SCARE) guidelines. Int J Surg. 2020;84:226–30. https://doi.org/10.1016/j.ijsu.2020.10.034
- Kuo H, Cain MP. Spontaneous bladder wall abscess in a child. Urology. 2004;63(4):2003–4. https://doi.org/10.1016/j.urology.2003.12.013
- Bamehriz F, Habib Z, Ahmed S. Bladder-wall abscess in a girl with neurogenic bladder. Pediatr Surg Int. 2000;16(1–2):138–9. https://doi.org/10.1007/ s003830050044
- Pratiwi R, Charlie V, Saptarini NM, Rahayu D. A polymer-based indicator for detecting dexamethasone in herbal medicine using polymethylmethacrylate (PMMA). Polym (Basel). 2023;15(13). https://doi.org/10.3390/polym15132862

- Giles AJ, Hutchinson MKND, Sonnemann HM, et al. Dexamethasoneinduced immunosuppression: mechanisms and implications for immunotherapy. J Immunother Cancer. 2018;6(1):1–13. https://doi.org/10.1186/ s40425-018-0371-5
- Geller AC, Brooks DR, Barber CE, Koh HK, Lew RA, Wax SPM. Advances in screening protocols for the detection of early bladder cancer. J Occup Med Published Online 1990:929–35. https://doi. org/10.1097/00043764-199009000-00036

### **Publisher's Note**

Springer Nature remains neutral with regard to jurisdictional claims in published maps and institutional affiliations.